

Supplementary Fig. 1. Immediate postoperative outcome photography

Postoperative on-table photograph demonstrating the free anterolateral thigh skin paddle, the free latissimus dorsi muscle covered with split-thickness skin graft and its skin paddle.



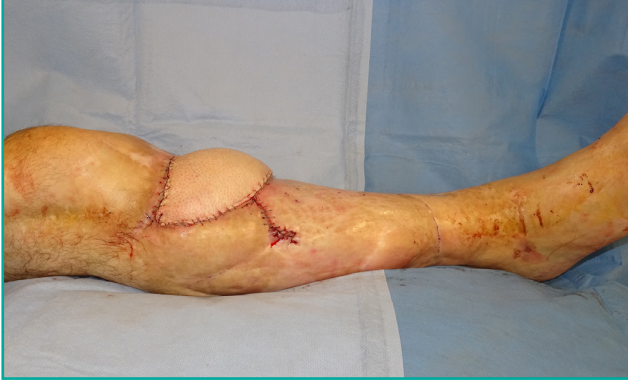

Supplementary Fig. 2. Day 7 postoperative outcome photograph

Postoperative day 7 photograph of the reconstructed lower limb.

